

Neurological Characteristics In Children With Cerebral Palsy: Clinical Patterns And Implications For Targeted Neurorehabilitation

¹ Farangisbonu Alisher qizi Doniyorova

² Dilfuza Babasheva Ramzitdinovna

¹ DSc., Associate Professor of the Department of Neurology and Folk Medicine, Tashkent State Medical University, Tashkent, Uzbekistan

² First-year Doctoral Student, Department of Neurology and Folk Medicine, Tashkent State Medical University Tashkent, Uzbekistan

Received: 05 Dec 2025 | Received Revised Version: 28 Dec 2025 | Accepted: 08 Jan 2026 | Published: 31 Jan 2026

Volume 08 Issue 01 2026 | Crossref DOI: 10.37547/tajmspr/Volume08Issue01-10

Abstract

Cerebral palsy is a leading cause of chronic motor disability in childhood and is characterized by persistent neurological impairments resulting from early brain injury. Despite the stability of the primary lesion, the neurological manifestations of cerebral palsy are highly heterogeneous and vary according to clinical form and dominant neurological syndrome [1, 2]. This study examines neurological characteristics in children with different forms of cerebral palsy, focusing on pyramidal, extrapyramidal, and cerebellar dysfunctions and their association with functional limitations [3]. A cohort of 150 children aged 6–16 years was analyzed, allowing identification of form-specific neurological patterns and their impact on motor performance and adaptive abilities [4]. The findings provide a neurological basis for differentiated neurorehabilitation and support the use of targeted therapeutic strategies to improve functional outcomes in children with cerebral palsy.

Keywords: Cerebral palsy, neurological characteristics, children, motor dysfunction, neurorehabilitation.

© 2026 Farangisbonu Alisher qizi Doniyorova, & Dilfuza Babasheva Ramzitdinovna. This work is licensed under a Creative Commons Attribution 4.0 International License (CC BY 4.0). The authors retain copyright and allow others to share, adapt, or redistribute the work with proper attribution.

Cite This Article: Farangisbonu Alisher qizi Doniyorova, & Dilfuza Babasheva Ramzitdinovna. (2026). Neurological Characteristics In Children With Cerebral Palsy: Clinical Patterns And Implications For Targeted Neurorehabilitation. The American Journal of Medical Sciences and Pharmaceutical Research, 8(01), 63–67. <https://doi.org/10.37547/tajmspr/Volume08Issue01-10>

1. Introduction

Cerebral palsy (CP) is a group of non-progressive neurological disorders resulting from early damage to the developing brain and remains one of the most common causes of persistent motor disability in childhood. According to epidemiological data, the prevalence of cerebral palsy ranges from 2 to 3 per 1,000 live births, with stable rates observed despite advances in perinatal

medicine [1]. The disorder is traditionally defined by impairments of movement and posture; however, contemporary neurological research emphasizes its complex and multisystem nature [2].

The clinical heterogeneity of cerebral palsy reflects the diversity of underlying neuropathological mechanisms. Lesions affecting cortical, subcortical, pyramidal, extrapyramidal, and cerebellar structures lead to distinct

neurological syndromes that determine motor phenotype, severity of functional impairment, and rehabilitation potential [3]. Spastic, dyskinetic, and ataxic forms of cerebral palsy differ not only in motor presentation but also in dominant neurological dysfunctions, which are often insufficiently differentiated in routine clinical practice.

In childhood, ongoing brain maturation and neuroplastic processes interact with fixed structural damage, resulting in dynamic changes in neurological manifestations. As a consequence, neurological characteristics in children with cerebral palsy may evolve over time and influence the development of motor skills, postural control, coordination, and adaptive behavior [4]. A detailed neurological assessment is therefore essential for accurate clinical characterization and prognosis.

Despite the recognized importance of neurological profiling, rehabilitation programs for children with cerebral palsy frequently focus on generalized motor training without adequate consideration of dominant neurological syndromes. This approach may limit therapeutic effectiveness and fail to address specific neurofunctional deficits [5]. Identification of form-specific neurological characteristics could provide a scientific basis for targeted neurorehabilitation and individualized therapeutic strategies.

In this context, the present study aims to analyze neurological characteristics in children with different clinical forms of cerebral palsy and to evaluate their clinical significance for the development of differentiated neurorehabilitation approaches.

Purpose of the Study

To evaluate neurological characteristics in children with different forms of cerebral palsy and to determine their clinical significance for targeted neurorehabilitation.

2. Methods

Study Design and Participants

A cross-sectional clinical study was conducted involving 150 children aged 6–16 years with a confirmed diagnosis of cerebral palsy. Participants were recruited from specialized pediatric neurology and rehabilitation centers. The diagnosis of cerebral palsy was established based on clinical history, neurological examination, and neuroimaging data, in accordance with international diagnostic criteria.

Children with progressive neurological diseases, severe uncontrolled epilepsy, genetic syndromes unrelated to cerebral palsy, or severe sensory impairments limiting neurological assessment were excluded from the study.

Clinical Classification

Patients were classified according to the dominant clinical form of cerebral palsy: Spastic diplegia (n = 62); Spastic hemiplegia (n = 41); Dyskinetic form (n=27); Ataxic form (n = 20).

Classification was based on prevailing motor phenotype and neurological signs identified during clinical examination.

Neurological Assessment

All participants underwent a comprehensive neurological examination performed by pediatric neurologists. The assessment focused on identifying dominant neurological syndromes and included evaluation of: Muscle tone distribution and severity of spasticity; Tendon reflex activity and presence of pathological reflexes; Voluntary motor control and selective movement ability; Coordination, balance, and gait patterns; Presence and severity of involuntary movements;

Postural stability and axial control.

Neurological findings were grouped into pyramidal, extrapyramidal, and cerebellar dysfunctions based on dominant clinical features.

Functional Assessment

Motor and functional abilities were evaluated using standardized clinical scales appropriate for pediatric populations. Particular attention was given to the level of motor independence, postural control, and the ability to perform age-appropriate daily activities.

Neurorehabilitation Intervention

A subgroup of children participated in a targeted neurorehabilitation program designed according to the dominant neurological syndrome. The program included syndrome-oriented motor training, balance and coordination exercises, and task-specific functional activities. Rehabilitation was carried out over a period of six months with regular clinical supervision.

Statistical Analysis

Statistical analysis was performed using descriptive and comparative methods. Quantitative data were presented as mean values with standard deviations. Group differences were analyzed using appropriate parametric and non-parametric tests. Statistical significance was defined as $p < 0.05$.

3. Results

Neurological Characteristics of the Study Population

Neurological examination revealed marked heterogeneity of clinical manifestations among children with cerebral palsy. The structure and severity of neurological deficits varied depending on the clinical form and dominant neurological syndrome.

Pyramidal dysfunction was identified as the leading neurological syndrome in children with spastic forms of cerebral palsy. These patients demonstrated increased muscle tone with a characteristic distribution pattern, hyperreflexia, and the presence of pathological reflexes. Impaired selective motor control and reduced dissociation of movements were consistently observed, particularly during complex motor tasks.

In children with spastic diplegia, neurological deficits were predominantly symmetrical and mainly involved

the lower extremities. Spastic hemiplegia was characterized by unilateral pyramidal insufficiency with asymmetry of posture, muscle tone, and voluntary motor activity. Upper limb involvement in this group was associated with limitations in fine motor skills and functional hand use.

Extrapyramidal and Cerebellar Syndromes

Children with the dyskinetic form of cerebral palsy exhibited dominant extrapyramidal dysfunction. Neurological examination revealed involuntary movements of varying intensity, fluctuating muscle tone, and impaired motor stability. Voluntary movements were often disrupted by dystonic or choreoathetoid activity, resulting in reduced movement precision and postural control.

In the ataxic form of cerebral palsy, cerebellar insufficiency was the leading neurological feature. These children demonstrated impaired coordination, postural instability, and disturbances of balance and gait. Hypotonia and delayed motor responses were frequently observed, contributing to difficulties in maintaining stable posture and performing coordinated movements.

Figure 1

DISTRIBUTION OF CEREBRAL PALSY FORMS (N=150)

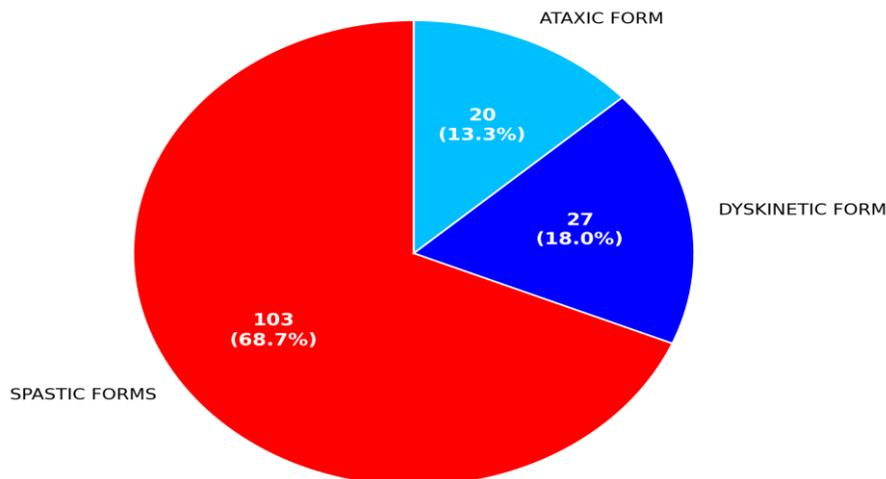

Figure 1 illustrates the distribution of clinical forms of cerebral palsy in the examined cohort. Spastic forms predominate, accounting for the majority of cases, which indicates a high prevalence of pyramidal dysfunction in the studied population. Dyskinetic forms are observed less frequently and reflect the contribution of extrapyramidal involvement, whereas ataxic forms represent the smallest proportion and are associated with cerebellar dysfunction. This distribution highlights the neurological heterogeneity of cerebral palsy and supports the need for differentiated diagnostic and neurorehabilitation approaches.

Functional Correlates of Neurological Syndromes

Analysis of functional outcomes demonstrated a close association between the dominant neurological syndrome and the level of motor independence. Children with isolated pyramidal dysfunction showed relatively preserved gross motor abilities but had limitations in fine motor coordination and endurance. In contrast, combined neurological syndromes were associated with more pronounced functional restrictions.

Extrapyramidal and cerebellar dysfunctions were linked to reduced postural stability, impaired gait control, and decreased adaptability to daily motor activities. Children with mixed neurological features demonstrated the lowest levels of functional independence.

Effect of Targeted Neurorehabilitation

Following six months of targeted neurorehabilitation, children receiving syndrome-oriented interventions demonstrated significant clinical improvement. Improvements included enhanced postural control, better coordination of voluntary movements, and partial reduction of pathological motor patterns.

The most pronounced positive changes were observed in children whose rehabilitation programs were specifically adapted to the dominant neurological syndrome. These children showed improved motor performance and increased ability to perform age-appropriate functional tasks.

4. Discussion

The present study demonstrates that neurological characteristics in children with cerebral palsy are strongly dependent on the clinical form of the disorder and reflect the involvement of distinct neural systems. The predominance of spastic forms observed in the

examined cohort is consistent with previous reports indicating that pyramidal tract damage represents the most common neuropathological substrate of cerebral palsy [1, 2].

The high prevalence of pyramidal dysfunction explains the dominance of increased muscle tone, hyperreflexia, and impaired selective motor control identified during neurological examination. These features significantly affect motor performance and limit the development of coordinated voluntary movements, particularly during complex motor tasks. Similar findings have been described in neuroimaging and clinical studies emphasizing the role of corticospinal pathway injury in spastic cerebral palsy [3].

In contrast, dyskinetic forms were characterized by extrapyramidal dysfunction, manifested by involuntary movements and fluctuating muscle tone. These neurological features are typically associated with lesions of the basal ganglia and related subcortical structures, leading to impaired motor stability and reduced functional adaptability [4]. Although less frequent, dyskinetic forms pose substantial challenges for rehabilitation due to the variability and unpredictability of motor output.

Ataxic forms represented the smallest proportion of cases and were associated with cerebellar insufficiency, impaired coordination, and postural instability. Previous studies have highlighted that cerebellar involvement in cerebral palsy, although relatively rare, has a pronounced impact on balance control and motor timing, which significantly limits functional independence [5].

The distribution of clinical forms illustrated in Figure 1 underscores the neurological heterogeneity of cerebral palsy and confirms that a uniform rehabilitation approach may be insufficient. The observed improvements following targeted neurorehabilitation support the concept that rehabilitation strategies should be based on dominant neurological syndromes rather than solely on motor severity. This syndrome-oriented approach allows for more precise therapeutic interventions and improved functional outcomes [6].

5. Conclusion

Neurological characteristics in children with cerebral palsy are heterogeneous and closely related to the clinical form and dominant neurological syndrome. Spastic forms are primarily associated with pyramidal

dysfunction, dyskinetic forms with extrapyramidal disturbances, and ataxic forms with cerebellar impairment. The distribution of these forms reflects underlying neuropathological mechanisms and determines functional limitations. Comprehensive neurological profiling provides a rational basis for targeted neurorehabilitation and contributes to improved motor performance and adaptive functioning in children with cerebral palsy.

Acknowledgments: We thank the participating families and clinical staff who made this research possible. This work was supported by the Tashkent State Medical University and the Ministry of Health of Uzbekistan.

References

1. Rosenbaum P., Paneth N., Leviton A., et al. A report: the definition and classification of cerebral palsy. *Developmental Medicine & Child Neurology*. 2007;49(S109):8–14.
2. Bax M., Goldstein M., Rosenbaum P., et al. Proposed definition and classification of cerebral palsy. *Developmental Medicine & Child Neurology*. 2005;47(8):571–576.
3. Krägeloh-Mann I., Horber V. The role of magnetic resonance imaging in elucidating the pathogenesis of cerebral palsy. *Developmental Medicine & Child Neurology*. 2007;49(2):144–151.
4. Himmelmann K., Uvebrant P. Dyskinetic cerebral palsy: a population-based study of children born between 1991 and 1998. *Developmental Medicine & Child Neurology*. 2011;53(3):246–251.
5. Krägeloh-Mann I., Cans C. Cerebral palsy update. *Brain and Development*. 2009;31(7):537–544.
6. Novak I., McIntyre S., Morgan C., et al. A systematic review of interventions for children with cerebral palsy: state of the evidence. *Developmental Medicine & Child Neurology*. 2013;55(10):885–910.